


**PATIENT PRESENTING CLINICAL SIGNS**

River Dean History: Possible foreign body.

**SPECIES** Physical Examination: N/A.

Canine Urinalysis: N/A.

CBC: N/A.

**BREED** Serum Biochemistry: N/A.

Labrador Mix Radiographic Findings: N/A

**SEX ULTRASONOGRAPHIC EXAMINATION OF THE ABDOMEN**

 FS **Urinary System**
**Age** Full urinary bladder with a normal thickness and appearance of the wall. Normal anechoic urine with no sediment or uroliths evident.

3 year

**WEIGHT** Normal trigone area, proximal urethra (0.3 cm), and iliac blood vessels.

60 # Iliac lymphadenomegaly (0.7 x 2.3 cm) with normal shape and echogenic appearance. Ureters not visualized.

**INTERPRETED BY** Normal renal size (left 5.7 cm, right 5.4 cm), echogenic appearance, cortico-medullary differentiation, pelvis, and capsule.

 Remo Lobetti, BVSc,  
 MMedVet (Med), PhD,  
 Dipl. ECVIM

**Reproductive System**

N/A.

**IMAGING PERFORMED BY** **Adrenal Glands**

Sonya Myers, DVM Normal position, echogenic appearance, size, and shape, Left 0.48/0.37 cm, right 0.48/0.64 cm.

**HOSPITAL NAME** **Spleen**

Oviedo Veterinary Care and Emergency Normal size (2.8 cm) and echogenic appearance. Smooth homogenous parenchyma, regular curvilinear capsule, and normal vasculature. No evidence of inflammatory, neoplastic, infarction, or infiltrative changes noted.

**REFERRING VET** **Liver**

Dr Caja Normal size, echogenic appearance, portal markings, and regular curvilinear capsule. No nodules or masses evident. Full gall bladder containing normal anechoic bile. Normal thickness and echogenic appearance of the gall bladder wall. Normal bile duct (0.3 cm).

**INVOICE** **Gastrointestinal**

303599

**DATE** Normal appearance of the stomach, duodenum, small intestine, ileo-cecal junction, and colon with no loss of layering, normal wall thickness (stomach 0.47 cm, duodenum 0.42 cm, jejunum 0.28 cm, colon 0.23 cm) and peristaltic activity, and no distension of the lumen. No obvious foreign body or evidence thereof evident.

11/24/22



**PATIENT** *Pancreas*

River Dean Normal size (right 1 cm) and echogenic appearance. Regular capsule. Normal echogenic appearance of the mesentery and fat surrounding the pancreas.

**SPECIES** *Free Abdomen*

Canine Mesenteric lymphadenomegaly (1.1 x 4.4 cm) with normal shape and hypoechogenic appearance. No ascites.

**BREED**

Labrador Mix

**ULTRASONOGRAPHIC FINDINGS**

**SEX** Primary Findings:

- Lymphadenomegaly.

**Age** Secondary Findings:

- None.

**WEIGHT**

60 #

**INTERPRETATION OF THE FINDINGS & FURTHER RECOMMENDATIONS**

Etiologies for the lymph nodes would be reactive, lymphadenitis, and infiltrative neoplasia.

**INTERPRETED BY** Further assessment that could be considered would be analysis of the ascitic fluid.

Remo Lobetti, BVSc,  
MMedVet (Med), PhD,  
Dipl. ECVIM

Specific therapy would be dependent on an etiological diagnosis.

**IMAGING PERFORMED BY**

Sonya Myers, DVM

**HOSPITAL NAME**

Oviedo Veterinary Care  
and Emergency

**REFERRING VET**

Dr Caja

**INVOICE**

303599

**DATE**

11/24/22



**PATIENT**

River Dean

**SPECIES**

Canine

**BREED**

Labrador Mix

**SEX**

FS

**Age**

3 year

**WEIGHT**

60 #

**INTERPRETED BY**

Remo Lobetti, BVSc,  
 MMedVet (Med), PhD,  
 Dipl. ECVIM

**IMAGING PERFORMED BY**

Sonya Myers, DVM

**HOSPITAL NAME**

Oviedo Veterinary Care  
 and Emergency

**REFERRING VET**

Dr Caja

**INVOICE**

303599

**DATE**

11/24/22

**IMAGES**

**Mesenteric lymph node**



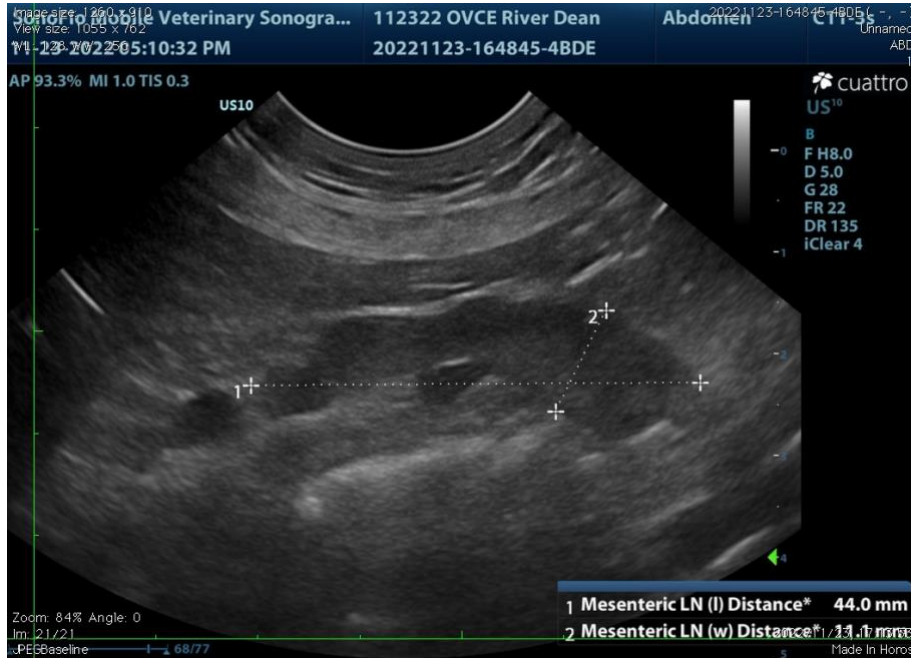

The information and recommendations provided are based on the images presented by the referring veterinarian. No evaluation can be communicated regarding pathology that was not visible in the image/video clips provided.

Thank you for this referral. If the clinical or image interpretation does not parallel your findings or if I can be of any further assistance, please contact me.

**Remo Lobetti, BVSc, MMedVet (Med), PhD, Dipl. ECVIM (Internal Medicine)**  
[rlobetti@mweb.co.za](mailto:rlobetti@mweb.co.za)